

Notions de base sur de la suture vasculaire

Dr. Chan Hon Lai

18 octobre 2025

HFR Fribourg - Hôpital cantonal
Clinique de chirurgie – CH-1708 Fribourg
www.chirfrib.ch

Porte-aiguille



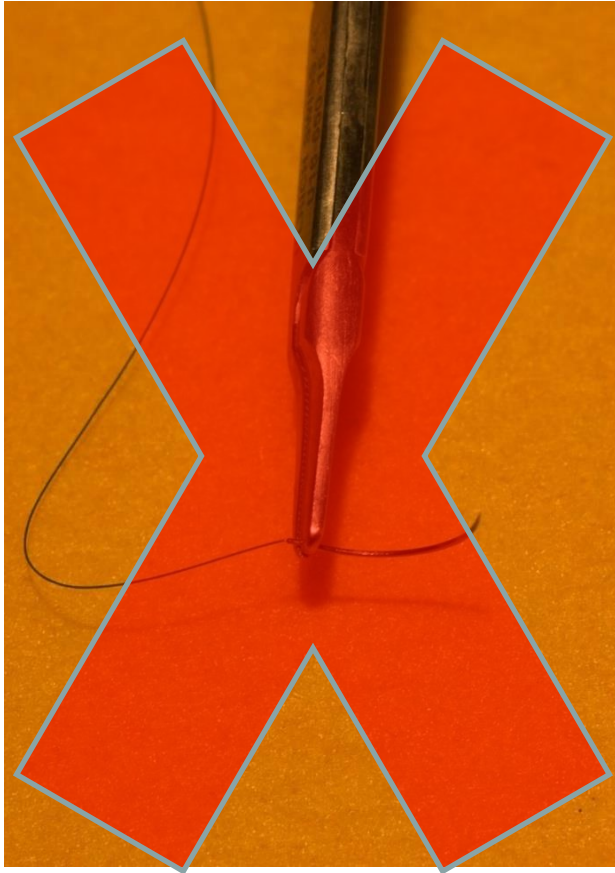

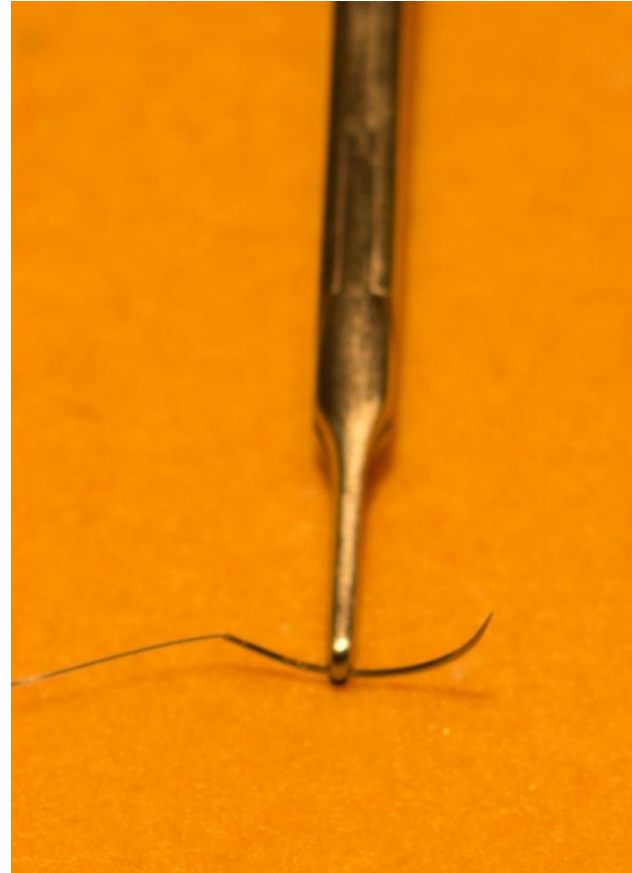

Porte-aiguille



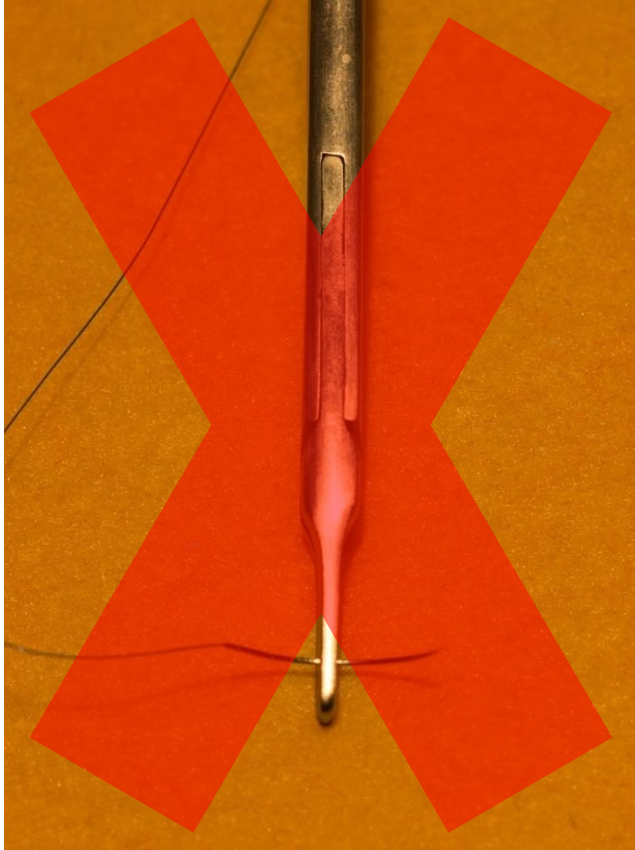

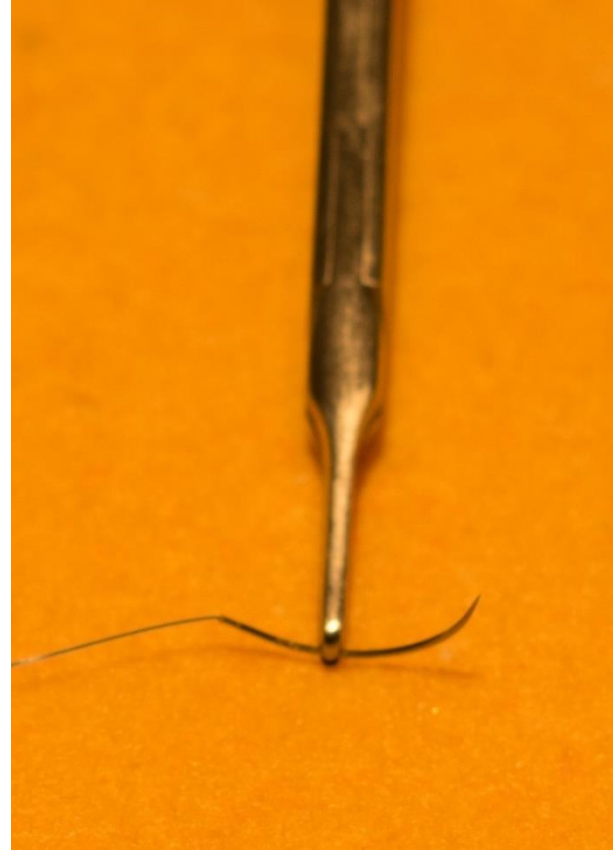

Porte-aiguille



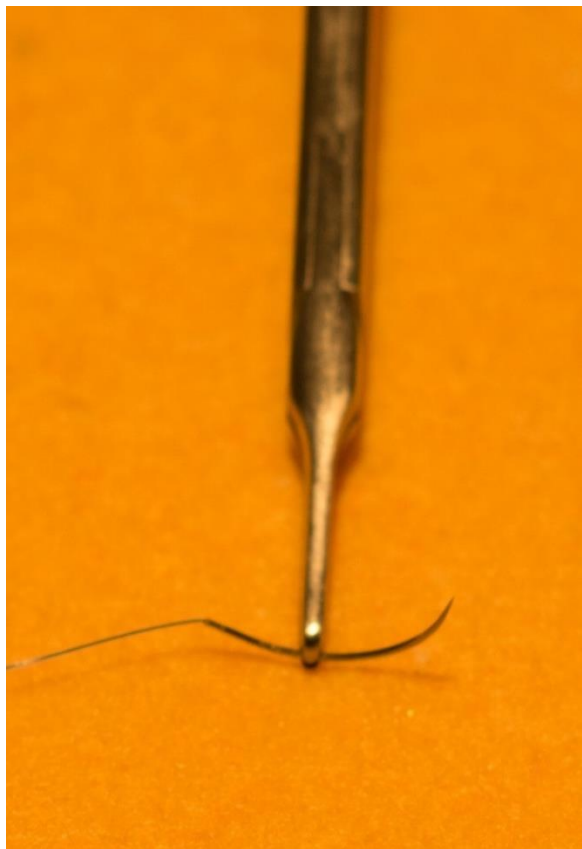

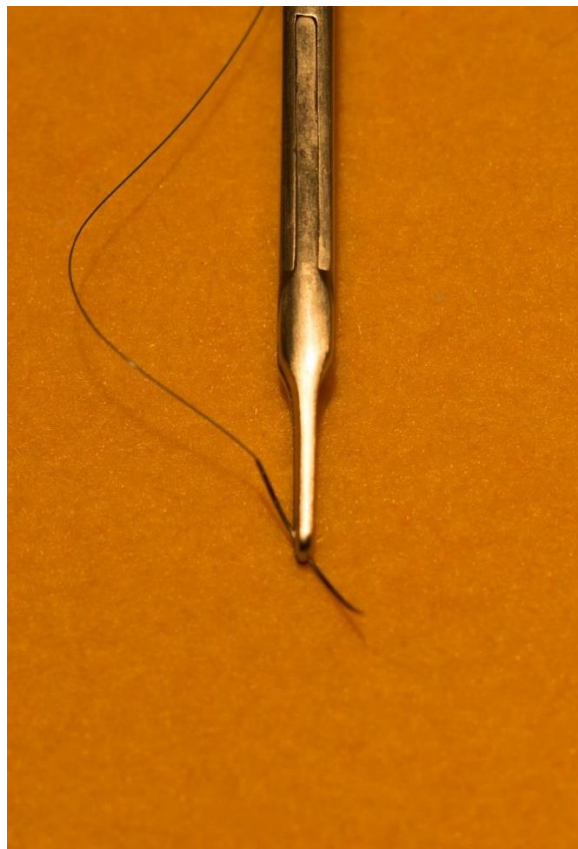

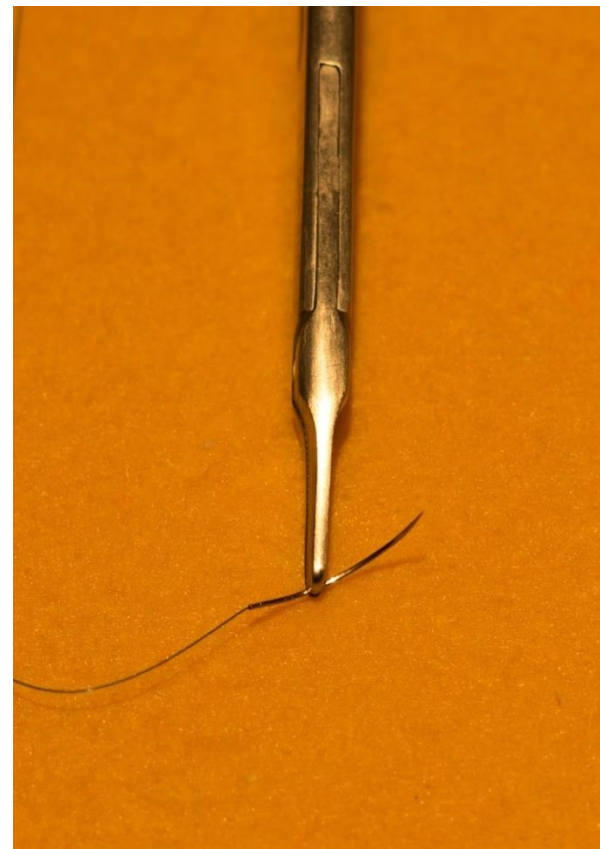

Porte-aiguille



Manipulation du fil



Manipulation du fil



Comment clamper une artère

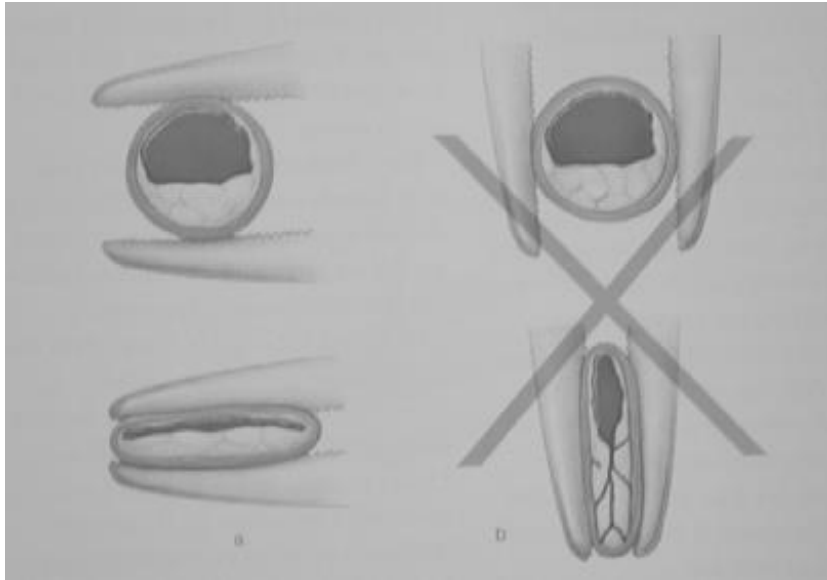

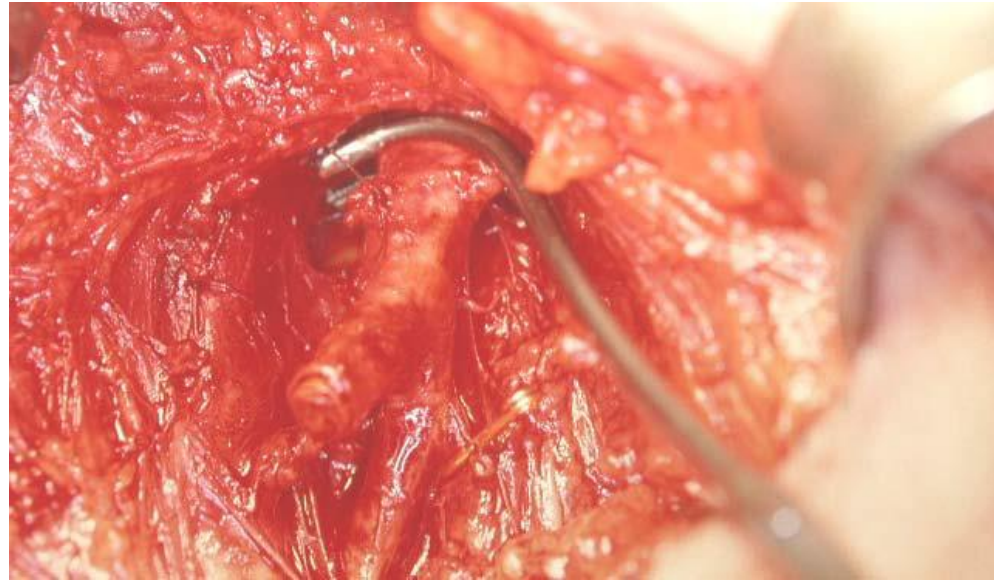

Arteriotomie

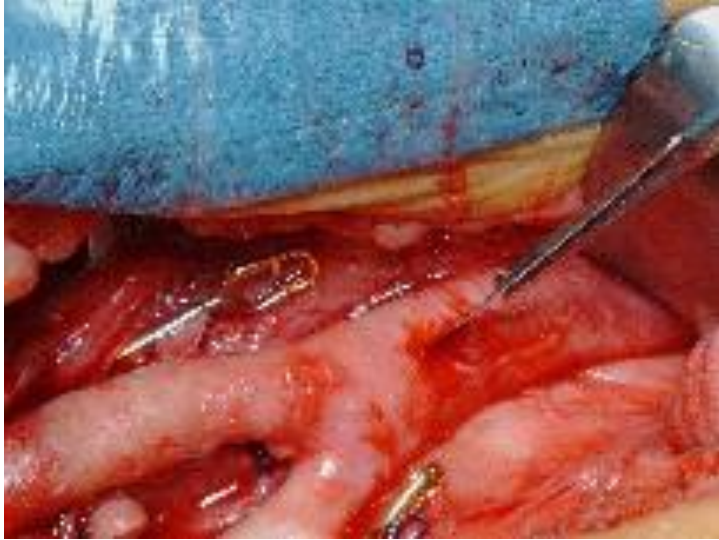

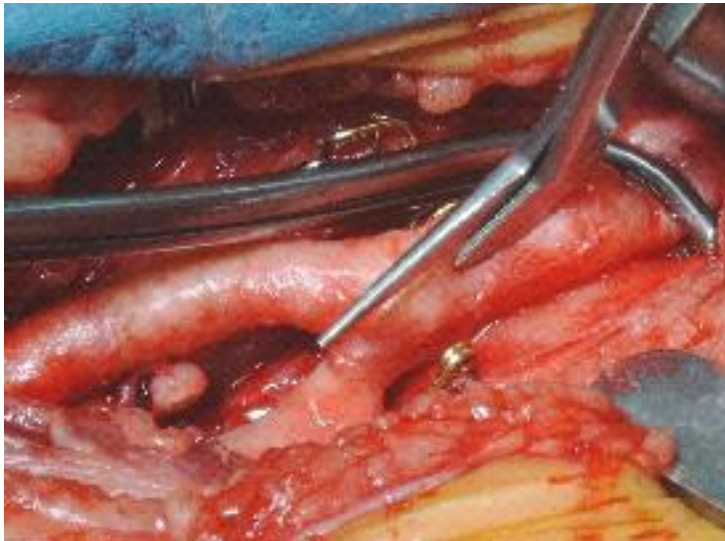

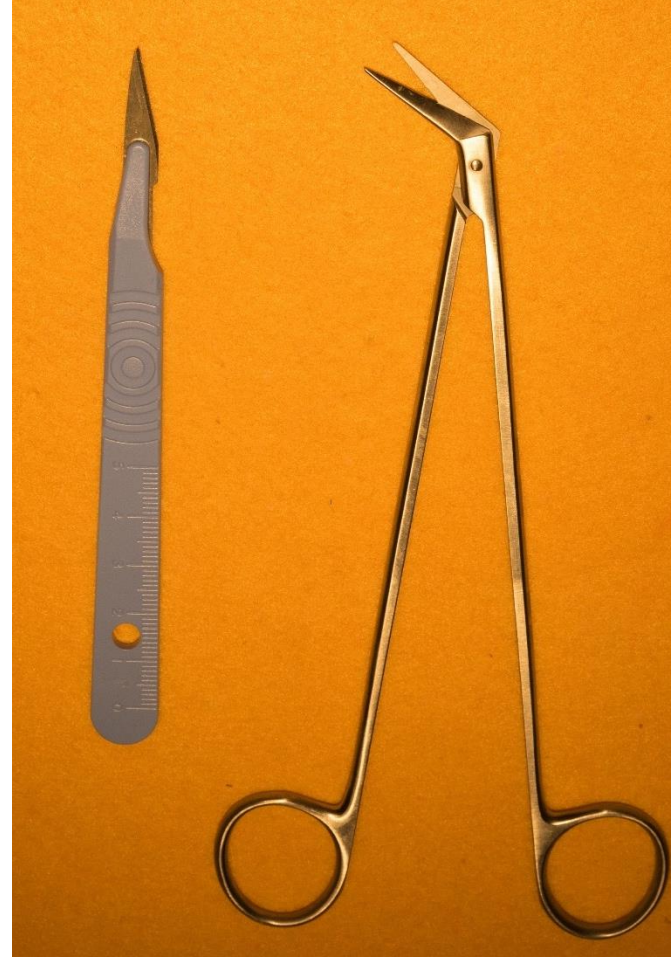

Lame 11 Ciseaux Pott

Comment suturer une artère: IN - OUT



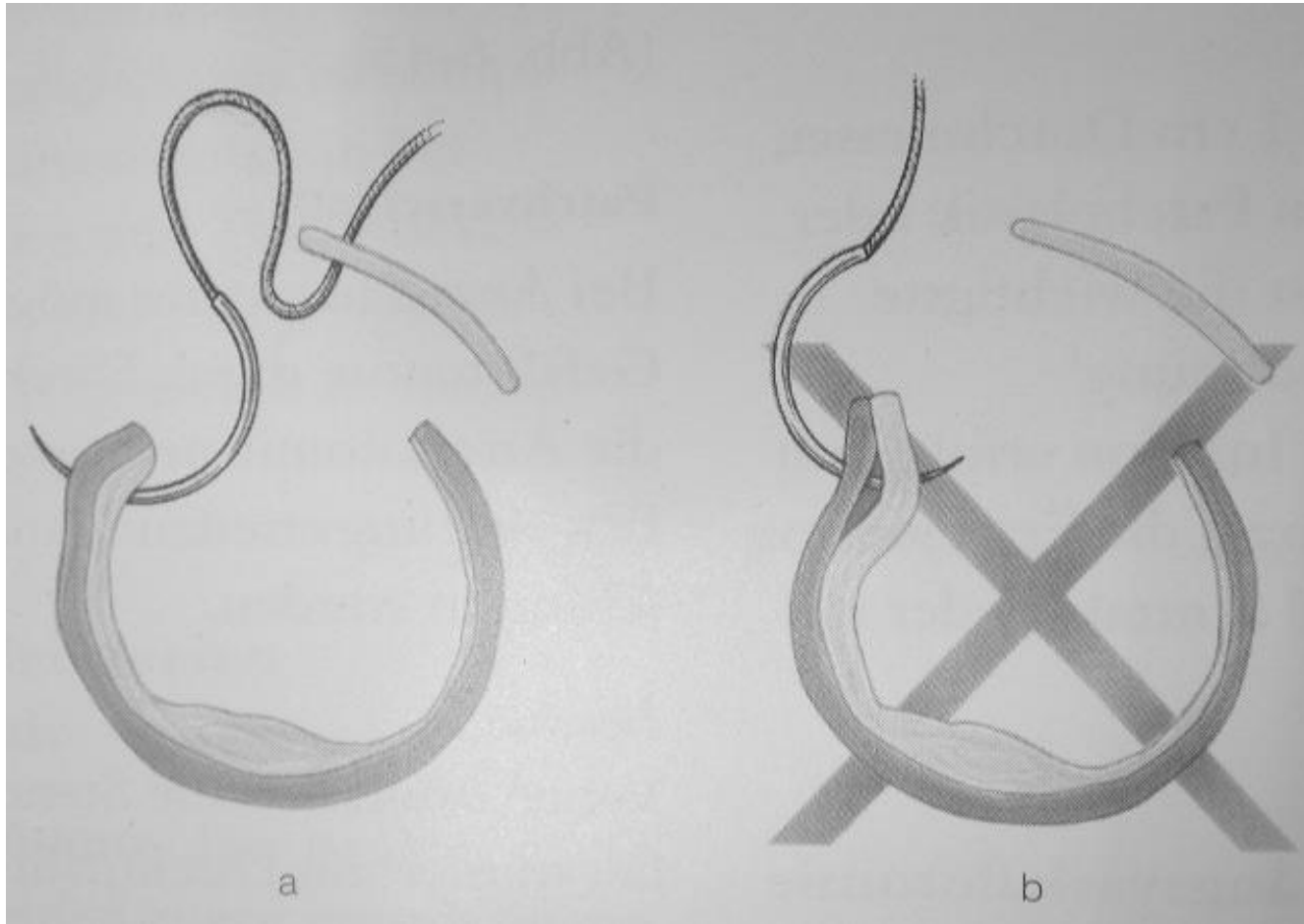

Assistance





Respecter les tissus!!!!

Situation pratique

Artériotomie transverse

- Ex: pour embolectomie

Sutures séparées

EMBOLECTOMY







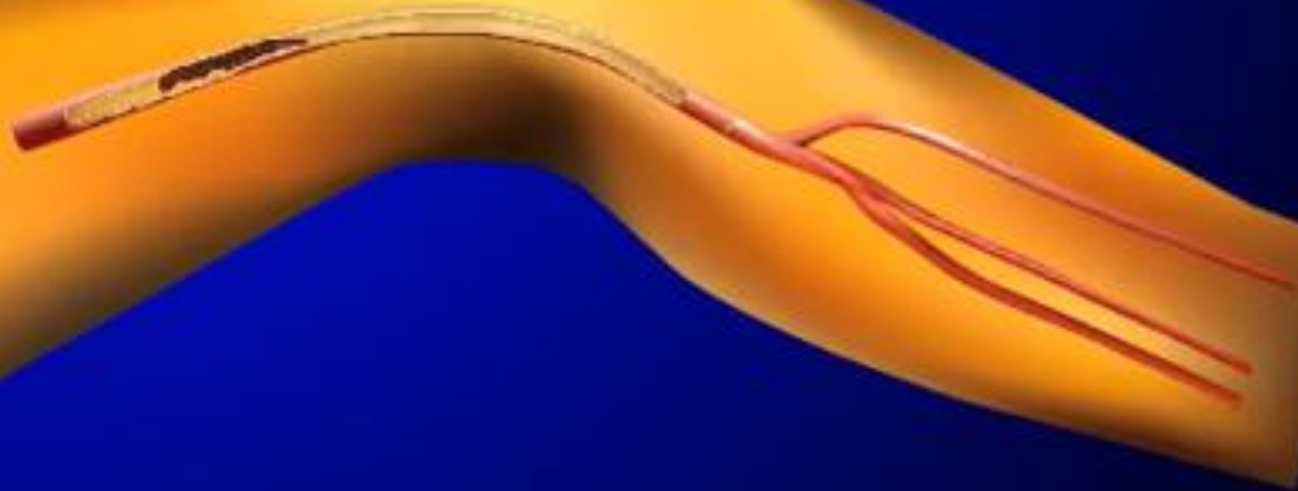

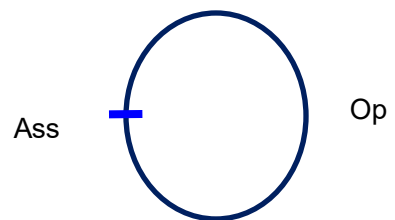

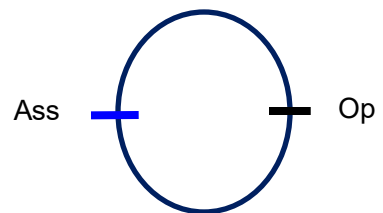

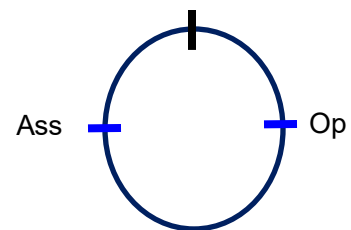

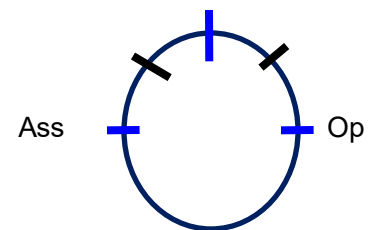

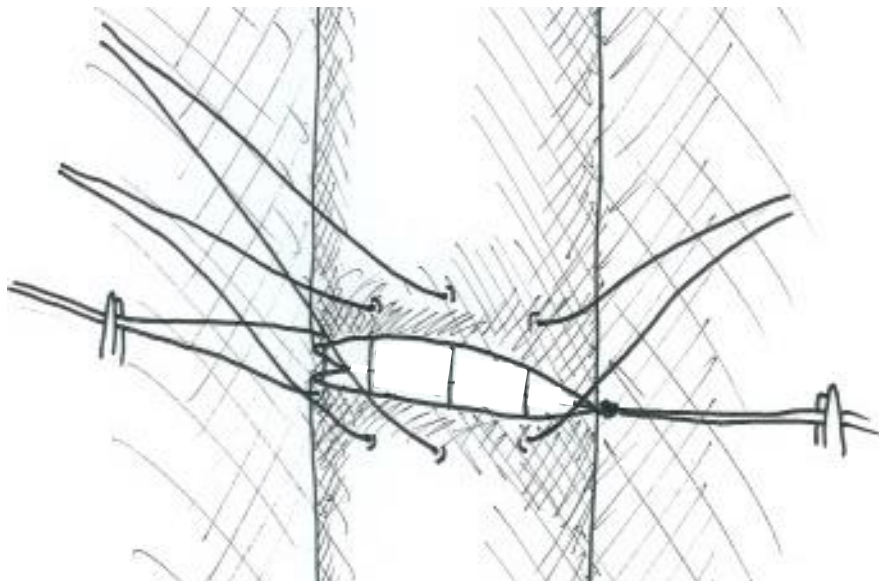

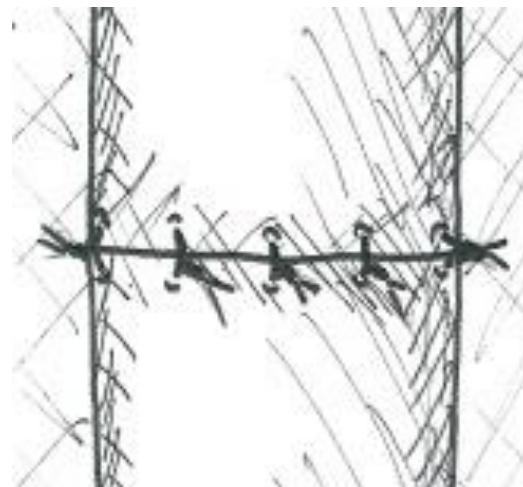

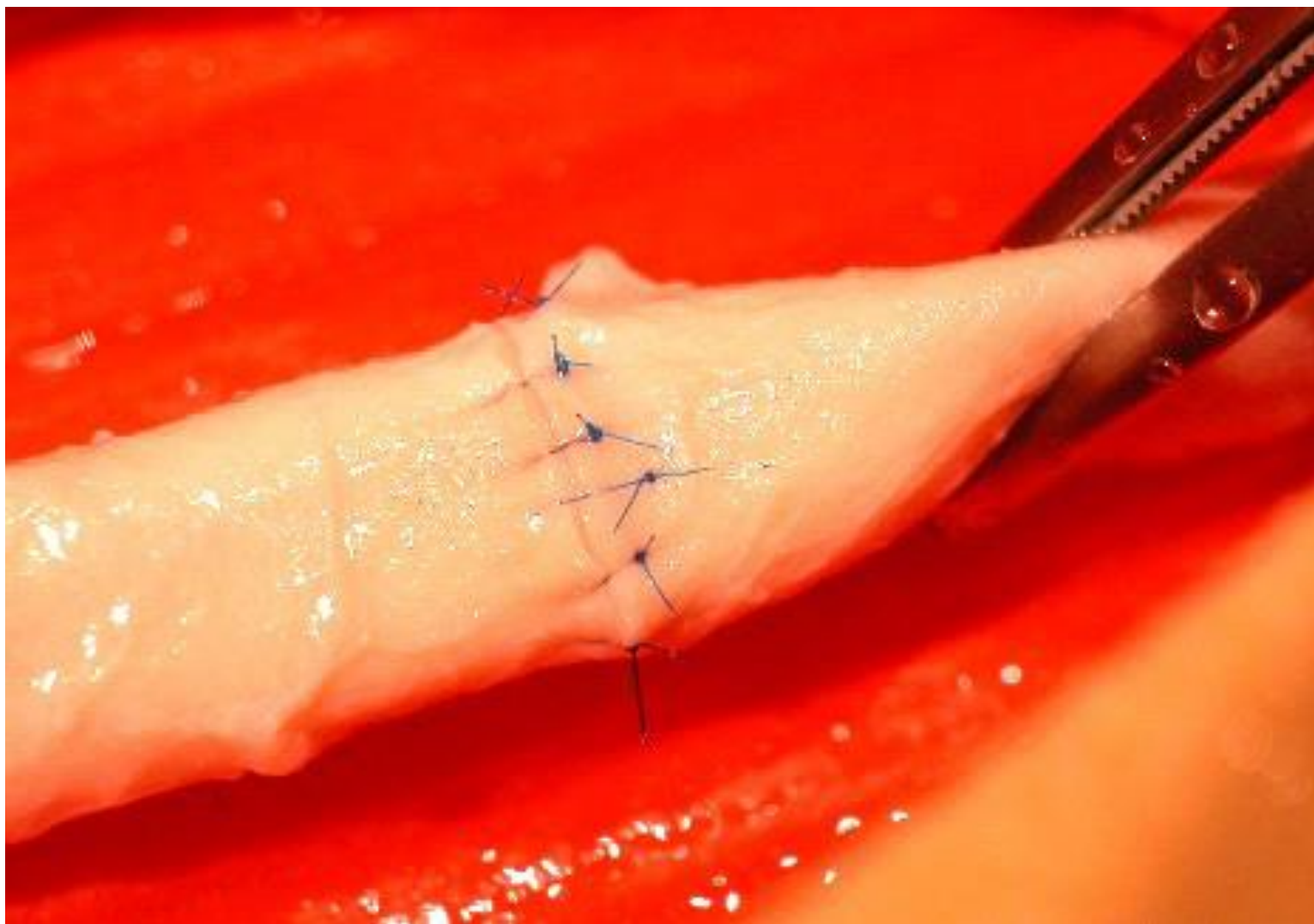

Pourquoi



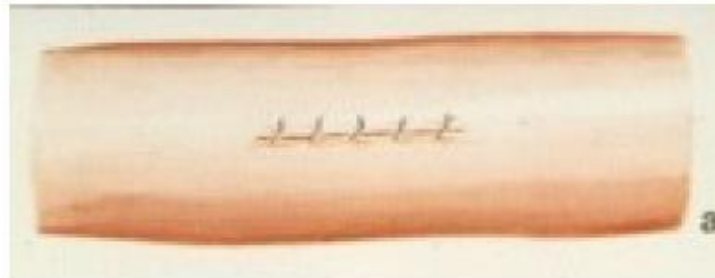

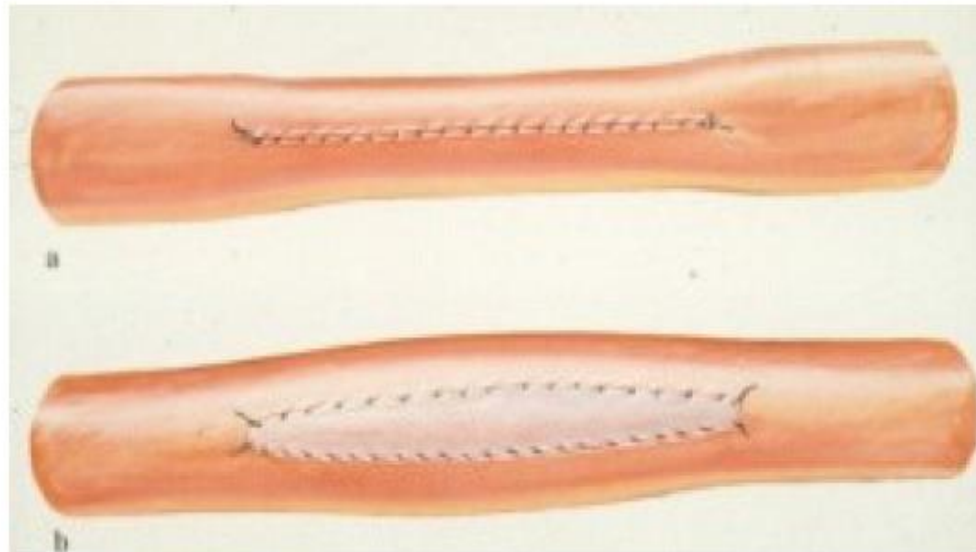

Situation pratique

Artériotomie longitudinale

- Ex: Thrombo-endartériectomie

Dans la plupart des cas: **Plastie d'élargissement**

Plastie d'élargissement



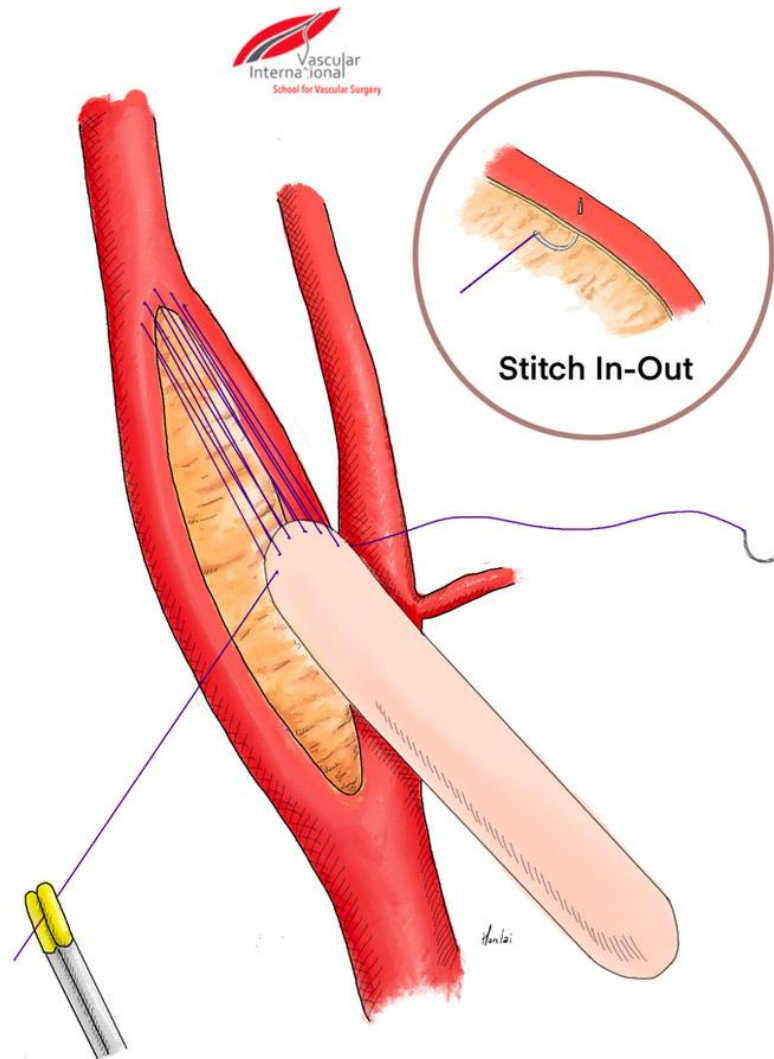

Plastie d'élargissement



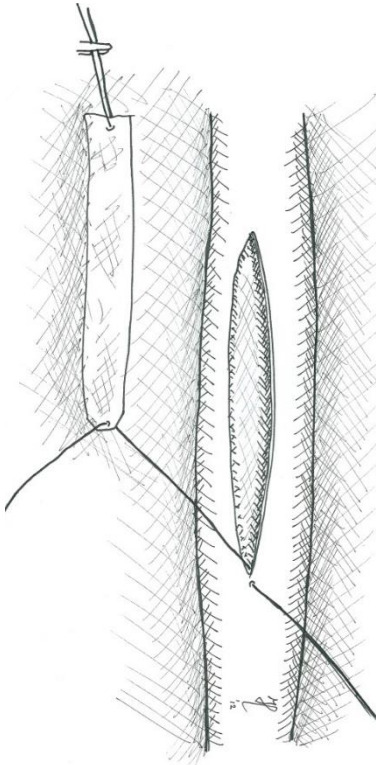

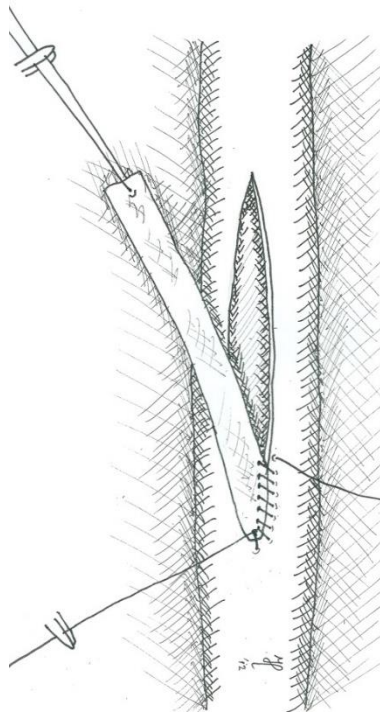

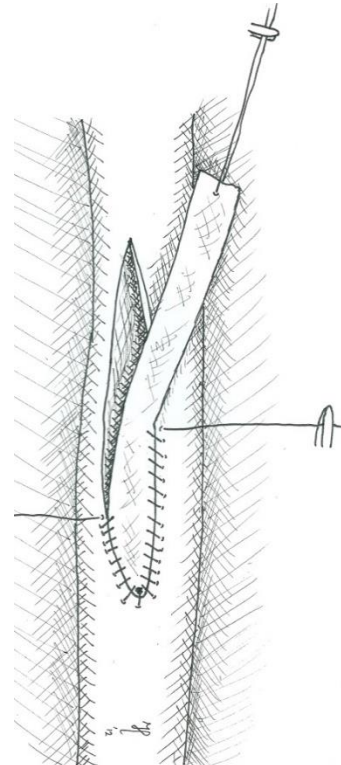

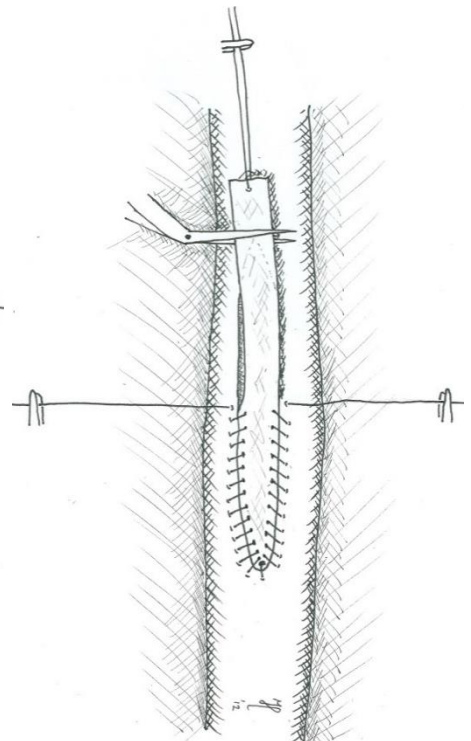

Plastie d'élargissement



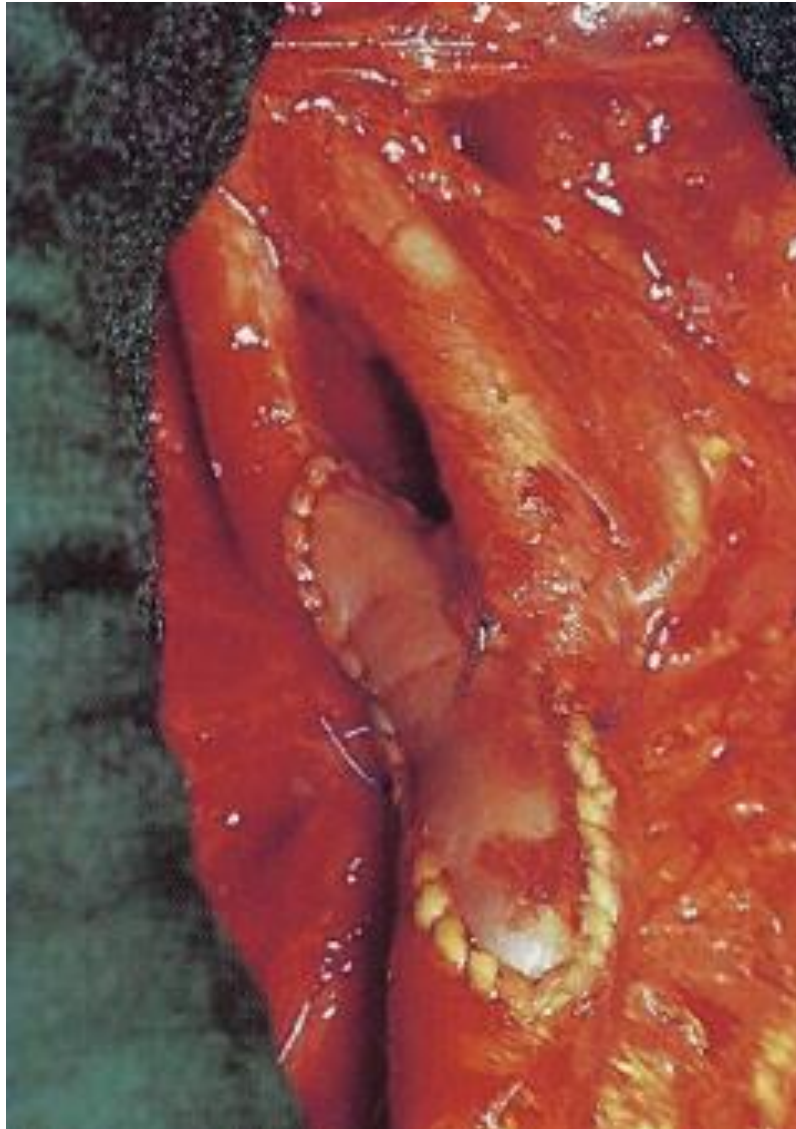

Merci pour votre attention

